Case Report

# ANATOMICAL OVERVIEW OF SUPRAORBITAL EXTENSION OF ETHMOID AIR CELLS - A CASE REPORT

# Shubha Srivastava, Kuldeep Singh

Department of Anatomy MMC, Muzaffarnagar

#### ABSTRACT

The development of paranasal sinuses is an intricate process that begins in intrauterine life and terminates in early adulthood. Among paranasal sinuses, the ethmoid cells or labyrinth are probably the most complex structures, being associated with the highest number of normal variants. Variations in the pattern of pneumatization of the ethmoid cells can be divided into intra and extramural cells. In the present case report the authors describe the extramural supraorbital cells as an anatomical variant of the ethmoid labyrinth and their relationship with adjacent structures.

Key Words: Paranasal sinuses, ethmoid sinuse and air cells, anatomical variants.

## INTRODUCTION:

The ethmoid, sphenoid, frontal and maxillary bones together with the hard palate are the major osseous structures related to the nose. Pneumatization of these bones results in a complex set of air cells, the paranasal sinuses, which originate as evaginations from the nose in the fifth month of fetal life<sup>1</sup> and are fully developed by eighteenth year of age. Ethmoid sinuses is considered as key stone of sinuses system<sup>2</sup>. Ethmoid complex is one in which bulk of ethmoid bones consists of two labyrinths with a highly variable internal arrangement of air cells into three clusters (anterior, middle and posterior) Fig.01,a,b. Cells that extend within the ethmoid complex to the frontal recess are intramural. Extensions to the agger nasi, supraorbital ridges, middle and inferior turbinate, orbital plate of the maxilla and posteriorly into the sphenoid bones are Extramural cells<sup>3,4</sup>. Out of this the extramural supraorbital cells consisting of superior ethmoid air cells usually of the anterior group can extend independently into the orbital roof.

#### **CASE REPORT:**

During the routine dissection of cadaver, in the dissection hall of Anatomy Department of Muzaffarnagar Medical College, when the orbital plate of frontal bone was broken we observed the bilateral

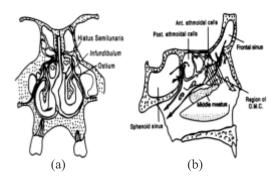

Fig.01 (a) Drawing of a coronal section at the level of the ostiomeatal unit depicts normal anatomy. (b) Drawing of a sagittal section of the nasal cavity depicts the posteroinferior pathways for the flow of secretions and the key position of the ostiomeatal complex (OMC).

extension of ethmoid air cells between the periorbita and orbital plate of frontal bone both on right and left side (Fig. 02). The superior ethmoid air cells of anterior group (extramural supraorbital cells) were seen extending independently into the orbital plate bilaterally. These cells were lager in size and extended lateral to the frontal sinuses and also above the posterior extensions of the frontal sinuses. The adjoining structures in the orbital cavity appeared normal on observation.

Address for Correspondence:

Dr Shubha Srivastava,

Department of Anatomy MMC, Muzaffarnagar,

Ph: 8979608605 email: shubha.srivastava2110@gmail.com

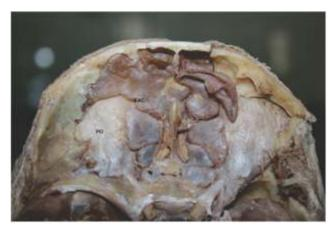

Fig. 02 showing bilateral extension of ethmoid air cells over the periorbita

EAC:-Ethmoid air cells, PO:-Periorbita,

## **DISCUSSION:**

The supraorbital ethmoid cells are anterior ethmoid cells that arise immediately behind the frontal recess and extend over the orbit through pneumatization of the orbital plate of frontal bone<sup>5</sup>. The ethmoid air cells during development tend to expand to occupy all available space, a phenomenon which is called "the struggle for a space of the ethmoid". Supraorbital ethmoid cells may simulate multiple frontal sinuses, type III frontal cells, suprabulbar cells, frontal bulla cells or interfrontal sinuses septal cells on coronal CT images<sup>7</sup>.

The presence of supraorbital extensions of anterior ethmoid air cells bilaterally into roof of orbit have been previously described by Som<sup>8</sup> and Vau Adayea<sup>9</sup> and were present in 7% of case which coincides with our case report. Earwaker. J<sup>10</sup>. reported the superior ethmoid cells extension into the ortibital roof in 8% of cases out of which 7% were bilateral. The expansion of ethmoid sinuses into the adjacent orbit has been reported in chronic allergic rhinitis where the ethmoid sinuses may be filled with polypoid tissue causing destruction of the delicate ethmoid septa<sup>11</sup>. Shruti Dhingra<sup>12</sup> reported pneumatization of orbital plate of frontal bone in 6.6% cases. The present case report the supraorbital extension between the orbital roof and the periorbita of which much literature is not available.

#### **CONCLUSION:**

The importance of anatomic variations as a predisposing cause for sinus disease particularly in

relations to ethmoidal complex, has been stressed by several authors. Recognition of anatomical variants of paranasal sinuses is of utmost importance to the physicians as well as surgeons in the management of patients with sinupathies.

## **REFERENCES:**

- 1. Ritter FN. The paranasal sinuses: anatomy and surgical technique. St Louis, Mo: Mosby 1978.
- 2. Terrier G. 1997. Rhinosinual endoscopy: diagnosis and surgery. Milano: Zambon.
- 3. Zinreich Sj, Kennedy DW. Rosenbaum AE. Paranasal sinuses: CT imaging requirements for endoscopic surgery. Radiology 1987;163:769-775
- 4. Bent JP, Cuilty- Siller C, Kuhn FA The frontal cells as a cause of frontal sinus obstruction. Am J Rhinol 1994;8:185-91.
- 5. Polavaram R, Devaiah AK, Sakai O et al (2004) anatomic variants and pearls-functional endoscopic sinus surgery. Otolarynogol Clin North am 37(2):221-42.
- 6. Seydel O, 1891. Uber die Nasenholen der hoheren Sougethiere und des Menschen. Gegenbaurs Morphol Jahrb 17:44-99.
- 7. Osguthorpe JD. Surgical causes of failure in endoscopic sinus surgery. Laryngoscope. 2000;110:177.
- 8. Som PM. CT of the paranasal sinuses. Neuroradiology 19985;27:189-201.
- 9. Van Alayea OE. Nasal sinuses: an anatomic and clinical consideration. Baltimore, Md: Williams & Wilkins, 1951.
- 10. Earwaker J. Anatomic variants in sinonasal CT Radiographics, 1993;13:381-514.
- 11. John R: HudginsPA: Sinonasal Imaging, Neuroimage clin. North Am. 1996,6: 319-332.
- 12. Dhingra Shruti et al, clincial rhinology: An International Journal, Sept-Dec 2009;2(3):15-19.